

Sample Endoscopy Center
1000 Main Street
Suite 101
Anytown, NY 10011

Pt Name: John Doe

DOB: 12/11/1976
Referral: David Alcid, MD
SS #: 26786548
Chart #: 132468
Date: 12/16/2002

COLONOSCOPY REPORT



1: Cecum: Appendiceal orifice



2: Ascending colon: Normal



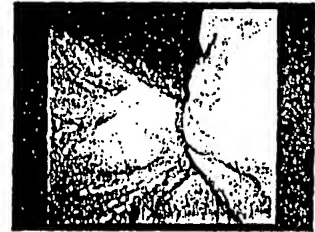

3: Anus: Internal hemorrhoids

Indications:

The patient is being seen for rectal bleeding and abdominal pain.

Procedure:

Colonoscopy was performed with the following results:

Findings:

Rectum: Internal hemorrhoids.

Sigmoid: Within normal limits.

Descending: Within normal limits.

Transverse: A 3 cm, pedunculated polyp was removed with snare electrocautery.

Ascending: Within normal limits.

Cecum: Within normal limits.

Impressions:

1. Colon polyp
2. Internal hemorrhoids

Fig I

Recommendations:

1. Await pathology
2. Primary care follow-up
3. Repeat colonoscopy in one year
4. Anusol HC suppositories qHS times 7 days

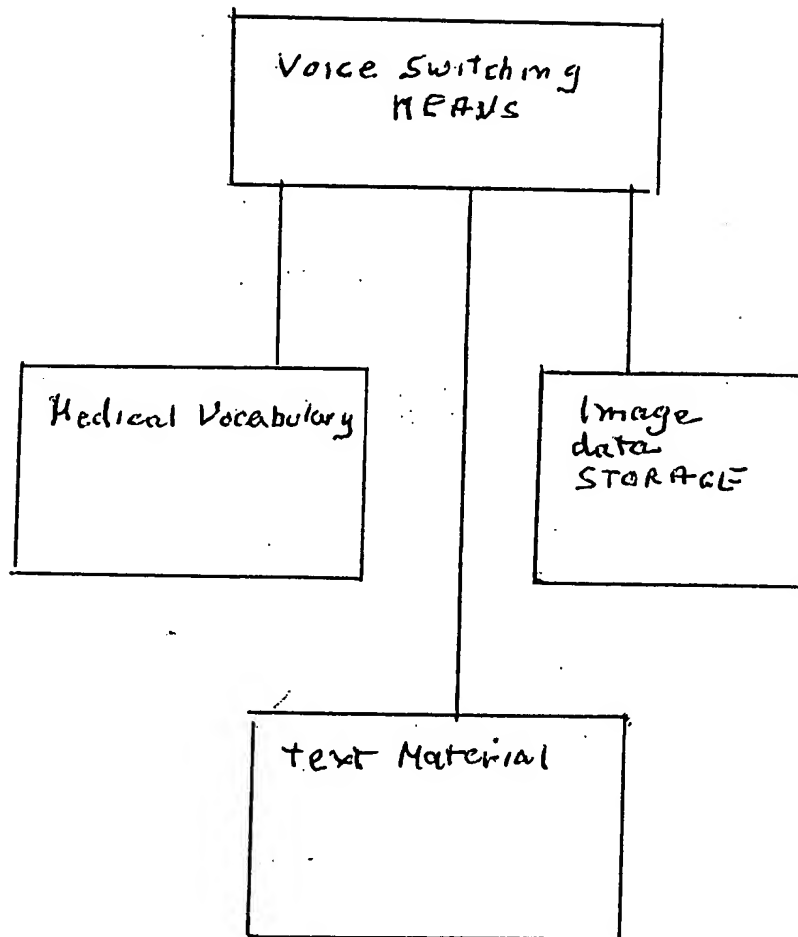

Fig 2